

Acute phosphate kidney injury superimposed on diabetic nephropathy

Sergio Bea¹, Maria Fernanda Silva¹, Caterina Benedito¹, Paz Pereyra¹, Jose Luis Moll¹, Jose Miguel Cruz¹, Nohelia Rojas², Ana García²

¹ Servicio de Nefrología

² Servicio de Anatomía Patológica

Hospital Universitario La Fe. Valencia, Spain.

Received for publication: 11/02/2009

Accepted in revised form: 10/03/2009

■ ABSTRACT

Diabetic nephropathy is an ever-increasing clinical entity which nonetheless goes frequently underdiagnosed and undertreated. We present the case of a long-term diabetic patient with poor glycaemic control treated at the Gastrointestinal Unit for rectorrhagia. A colonoscopy was recommended and the patient was prepared with high doses of a phosphate and sodium-based purgative (Fosfosoda^R). The patient then developed acute renal failure requiring haemodialysis. He has not recovered to date, and remains on dialysis. Renal biopsy confirmed a suspected phosphate nephropathy, superimposed on chronic diabetes nephropathy data meaning the patient is high risk for this kind of purgative, and more care should have been taken when prescribing it.

Key-Words:

Acute renal failure, diabetic nephropathy, phosphate nephropathy.

these patients will develop diabetic nephropathy¹. Microalbuminuria can be reduced or stabilised if there is adequate glycaemia and blood pressure control, both considered main risk factors for progression of nephropathy¹. Diabetic nephropathy is a clinical entity with scarce initial symptomatology^{1,2}. Stages I, II and III are practically asymptomatic and on many occasions this pathology goes unnoticed. For this reason, preventive measures should be taken when using diagnostic techniques as is the case with use of Fosfosoda^R prior to a colonoscopy. Phosphate nephropathy is a clinical-pathological entity that occurs after the oral ingestion of great quantities of the abovementioned substance prepping for colonoscopies. Average daily phosphate ingestion is approximately 1g and that used for a colonoscopy is about 11.6g of phosphorous in 24h⁴. The pathogenesis is not fully known, but believed to be due to renal tubular and interstitial deposits of calcium phosphate⁴, associated also with volume depletion⁵.

■ INTRODUCTION

Type 1 and type 2 diabetic nephropathy are leading causes of chronic renal disease worldwide. During the course of the disease, approximately 20-30% of patients will develop microalbuminuria after a mean disease duration of 15 years and circa half of

■ CASE REPORT

We present the case of a 57 year-old male with no known allergy to drugs and whose most outstanding personal medical details were long-term high blood pressure (BP) treated with 160 mg/day Valsartan and 20 mg/day Manidipine, to satisfactory control; dysli-

paemia treated with 20mg/day Atorvastatin; and diabetes mellitus type 2, diagnosed more than 15 years ago. The patient took Glargine insulin 6 UI/sc/day with a rapid insulin pattern according to glycaemias. Patient had poor controls and secondary diabetic retinopathy associated with 100% and 80% loss of vision in the right and left eyes, respectively. Until three years ago, the patient had been a smoker and used to drink a moderate amount of alcohol. Some years back the patient suffered a car accident, with fracture of arm and leg, needing surgery and blood transfusions. From the nephro-urological viewpoint, there were no special records of interest. The patient was being treated at the Gastrointestinal Unit for rectorrhagia. Given his symptoms, he underwent a colonoscopy and was given high doses of an oral phosphate-sodium purgative (Fosfosoda[®]). The colonoscopy revealed a polyp which was pending polypectomy. The day after the colonoscopy, the patient's general symptoms worsened: asthenia, anorexia, nausea and vomiting, and reduction in diuresis. A blood test revealed creatinine of 10mg/dl at 6 days post-colonoscopy, (patient's baseline creatinine values were 1.2 mg/dl). A second blood test some days later revealed creatinine 13.5 mg/dl and potassium 5.9 mEq/L. Given the patient's general deterioration and blood test results, the patient was referred to our hospital's emergency service. Other than taking the oral purgative, the patient said he had not taken anti-inflammatories or nephrotoxic antibiotics, but admitted he had not taken insulin for 6 days because of repeated hypoglycaemias. He presented no

oedema or macroscopic alterations in urine. In the blood test that the patient brought with him, apart from kidney function, high levels of phosphorous were noted (6.15 mg/dl) despite the colonoscopy being performed 15 days before and the fact that the patient had eaten very little at the time. Given the patient's significant kidney function deterioration and his poor clinical status, the right femoral vein was cannulated as access for haemodialysis. Valsartan treatment ceased and the patient was hydrated. The initial clinical suspicion was phosphate nephropathy as the patient's clinical progress was satisfactory, but not his renal function. A renal biopsy was performed showing diabetic nephropathy (Figures 1 and 2) with positive Von Kossa staining revealing phosphate deposits (Figure 3). Ultrasound scan showed both kidneys were of normal location, size and ecomorphology, with good corticomedular differentiation, with no evidence of tract ectasia, kidney stones or expansive lesions. Proteinuria was detected in the urine (0.9 g/day). Laboratory data did not support any autoimmune or tumoural cause or any other aetiology other than diabetes and phosphate nephropathy to explain the patient's renal failure. Despite the patient maintaining good diuresis, his kidney function did not improve. The temporary access was changed to a semipermanent one (Tesio-type catheter with subcutaneous tunnel). He was discharged from hospital to continue haemodialysis in the Dialysis Unit assigned to him. When a viral serology for HIV, HBV and HCV was performed predialysis, he was found positive for HCV.

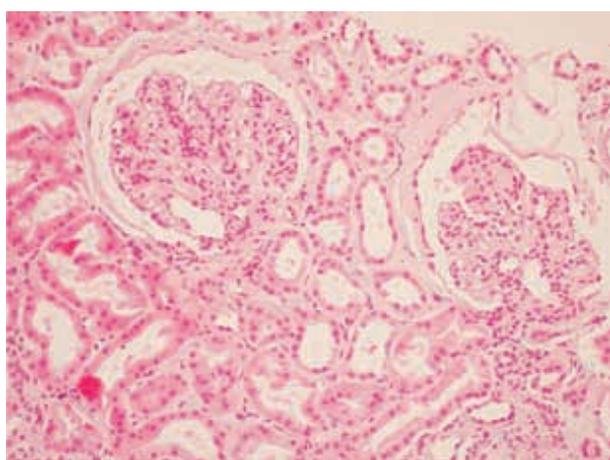

Figure 1

Changes compatible with diabetic nephropathy. Hematoxilina-eosina

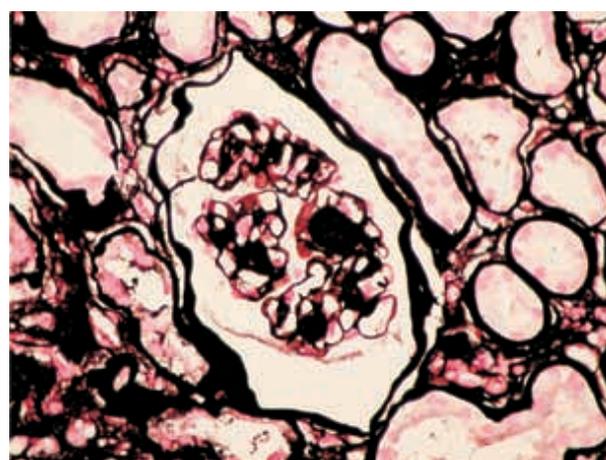

Figure 2

Kimmelstiel-Wilson's nodular formation characteristic of diabetic nephropathy. Silver stain

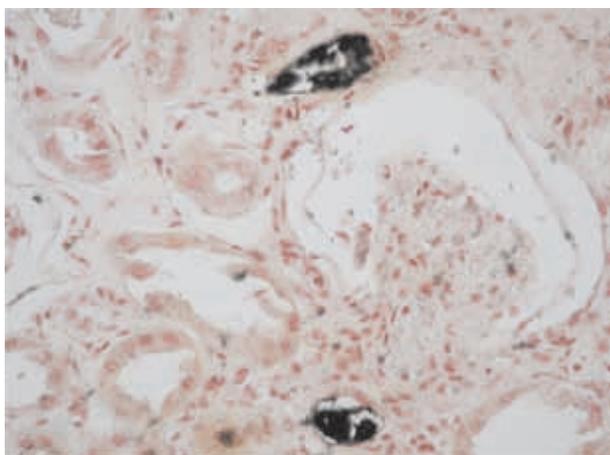

Figure 3

Von Kossa positive staining revealed phosphate deposits

DISCUSSION

While diabetic nephropathy is the most common aetiology of chronic renal failure in Western countries, this entity presents scarce initial symptomatology^{1,2}. Stages I, II and III (Mogensen *et al.*) appear to be practically asymptomatic and go unnoticed in many cases, especially for physicians who are not familiar with nephrology¹⁻³. Therefore despite normal renal function in routine blood tests, patients can in fact have reduced renal function⁴. This could also be true of elderly patients^{4,5}, hypertensive patients with poor control or long-term evolution⁵. These patients are more sensitive to injuries caused by nephrotoxic drugs, iodinated contrasts or sodium-phosphate purgatives. For this reason, we must always be aware with these patients to prevent kidney injury and to take timely steps to avoid or reduce renal damage. In our case, that of preparing a patient for a colonoscopy with high doses of a sodium phosphate-based purgative in which potential subclinical renal damage can be suspected, special attention should be paid following preventive measures applied. These include correct hydration of the patient avoiding, any possible added prerenal component⁶, suspension of potentially nephrotoxic drugs such as IECAs, ARA II, AINEs, IDR, diuretics, prior to the preparation⁵ and use of polyethylene glycol and magnesium citrate purgatives instead of sodium phosphate-based purgatives based⁷. However, if the use of

Fosfosoda^R is necessary, use doses as low as possible and increase interval between doses⁸.

The risk of developing acute renal failure after preparation with Fosfosoda^R in the general population is 1-4%⁹. Hence, it is important to detect the population with concomitant risk factors and apply the preventive measures previously described to minimise renal injury. Therefore, at least one control blood test must be run^{3,9} in patients having a colonoscopy with Fosfosoda^R to obtain levels of glycaemia, urea, creatinine (with this we should be able to estimate glomerular filtration rate), sodium and potassium, calcium and phosphorus, as well as a urine sample to measure microalbumin^{3,9}.

Conflict of interest statement. None declared.

References

1. Radbill B, Murphy B, Leroith D. Rationale and strategies for early detection and management of diabetic kidney disease. *Mayo Clin Proc.* 2008;83:1373-81
2. Barit D, Cooper ME. Diabetic patients and kidney protection: an attainable target. *J Hypertens* 2008;26 (Suppl):S3-S7
3. Jerums G, Premaratne E, Panagiotopoulos S, Clarke S, Power DA, MacIsaac RJ. New and old markers of progression of diabetic nephropathy. *Diabetes Res Clin Pract* 2008;82 (Suppl 1):S30-S37
4. Khurana A, McLean L, Atkinson S, Foulks CJ. The effect of oral sodium phosphate drug products on renal function in adults undergoing bowel endoscopy. *Arch Intern Med* 2008;168:593-7
5. Sica DA, Carl D, Zfass AM. Acute phosphate nephropathy—an emerging issue. *Am J Gastroenterol* 2007;102:1844-7
6. Barclay RL, Depew WT, Vanner SJ. Carbohydrate-electrolyte rehydration protect against intravascular volumen contraction during colonic cleansing with orally administered sodium phosphate. *Gastrointest Endosc* 2002;56:633-638
7. Russmann S, Lamerato L, Marfatia A, Motsko SP, Pezzullo JC, Olds G, Jones JK. Risk of impaired renal function after colonoscopy: a cohort study in patients receiving either oral sodium phosphate or polyethylene glycol. *Am J Gastroenterol* 2007;102:2655-63
8. Rex DK. Dosing considerations in the use of sodium phosphate bowel preparations for colonoscopy. *Ann Pharmacother* 2007;41:1466-75
9. Lien YH. Is bowel preparation before colonoscopy a risky business for the kidney? *Nat Clin Pract Nephrol* 2008;4:606-14

Correspondence to:

Dr Sergio Bea
Servicio de Nefrología
Hospital Universitario La Fe
Av. de Campanar 21
46009 Valencia, Spain
E-mail: serbegr@yahoo.es